Immediate Implant placement
Maxillary laterals with severe periodontal bone loss

Surgical Video (2010)

Dr. Thomas Han
Dr. Dan Nelson



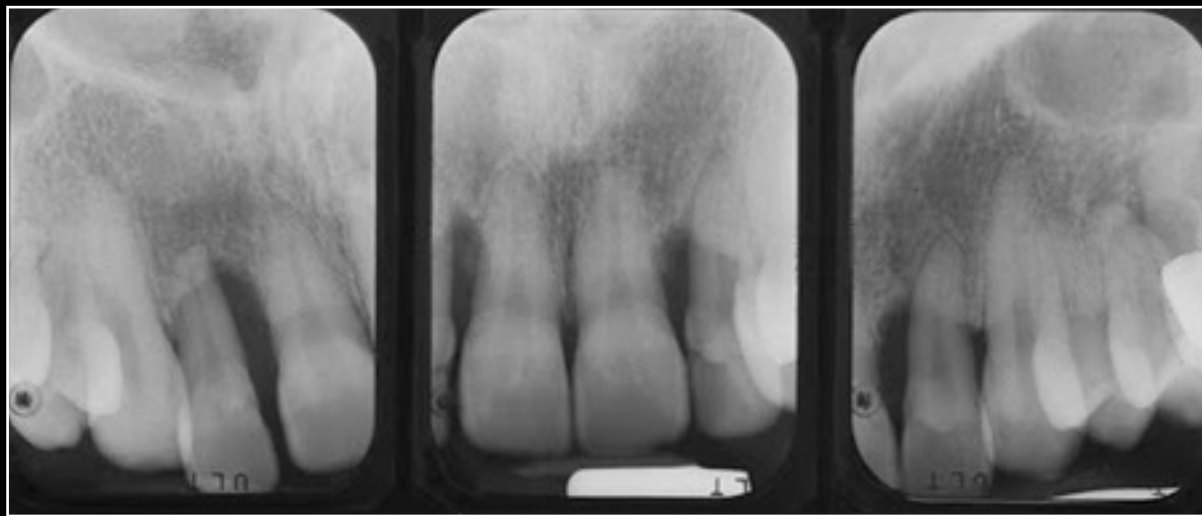

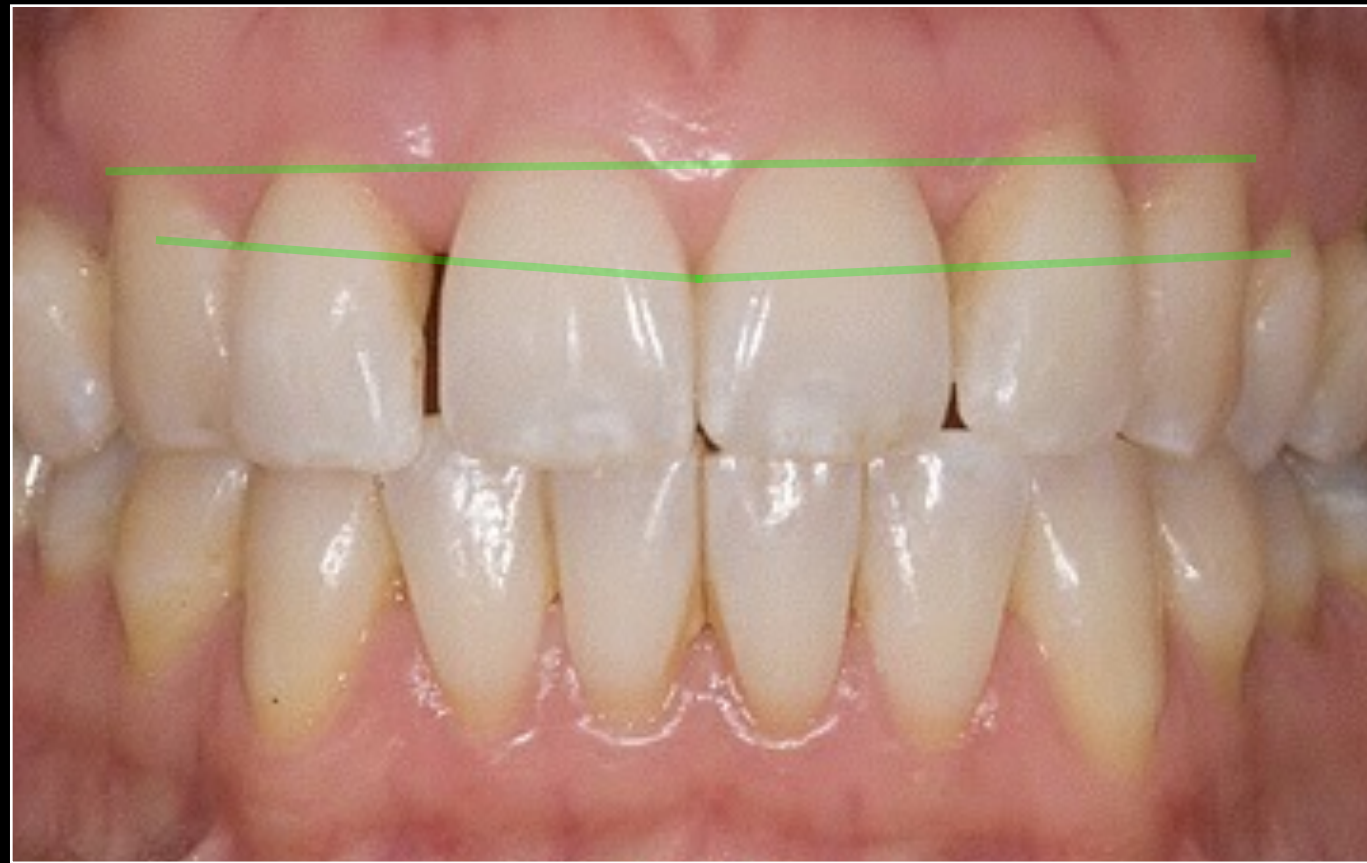

Voltage: 90.0 kV
Amperage: 5.0 mA
Part: ---
Exp. Time: 17500 ms
Rotation History: Z: 30.6 X: 27.7
Original Angle: 0.0 deg.

Phys. Filter:
Conv. Filter: D: 001
Slice Interval: 0.640 mm
Slice Thickness: 0.640 mm



Zoom: 73.77%

Slice Position		Volume Position	
Z	-3.800 mm	Z	+0.000 mm
Y	+1.412 mm	Y	+0.000 mm
X	+4.940 mm	X	+0.000 mm



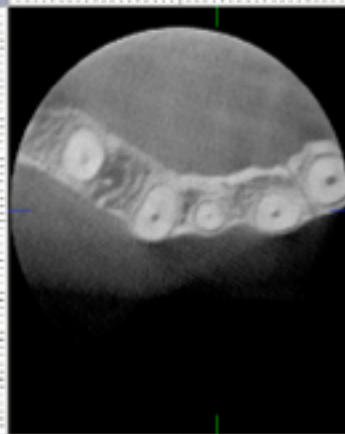

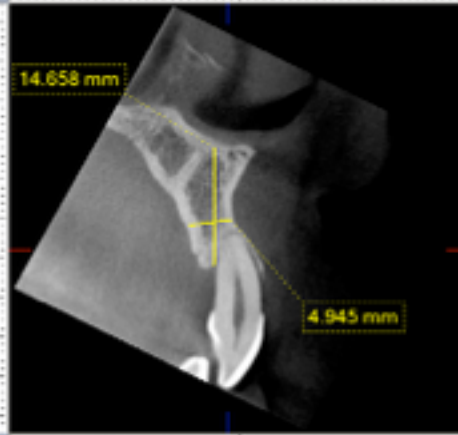

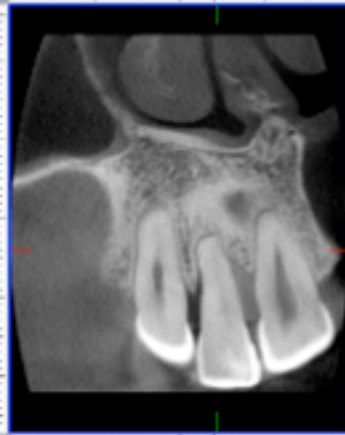

Voltage: 90.0 kV
Amperage: 5.0 mA
Part: ---
Exp. Time: 17500 ms
Rotation History: Z: -30.7 X: 29.6 Y: 5.8
Original Angle: 0.0 deg.

Phys. Filter:
Conv. Filter: D: 001
Slice Interval: 0.640 mm
Slice Thickness: 0.640 mm



Zoom: 72.43%

Slice Position		Volume Position	
Z	-2.767 mm	Z	+0.000 mm
Y	+0.443 mm	Y	+0.000 mm
X	-2.753 mm	X	+0.000 mm











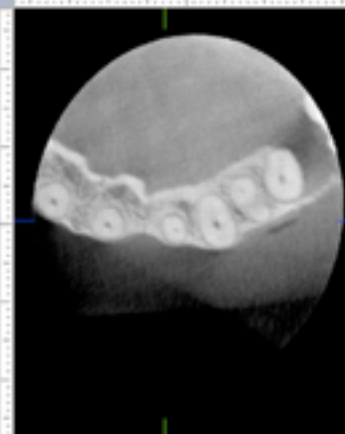

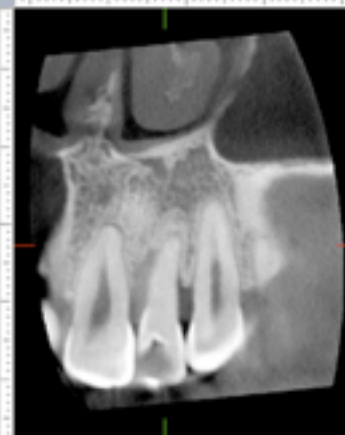

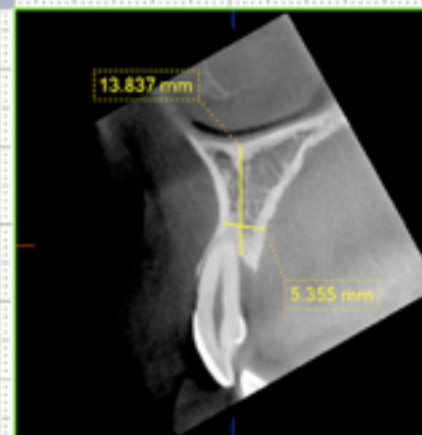

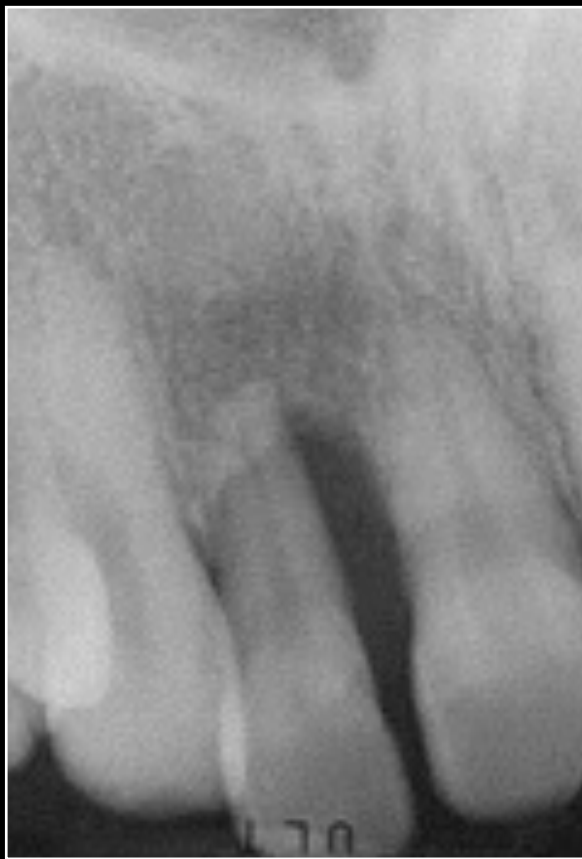

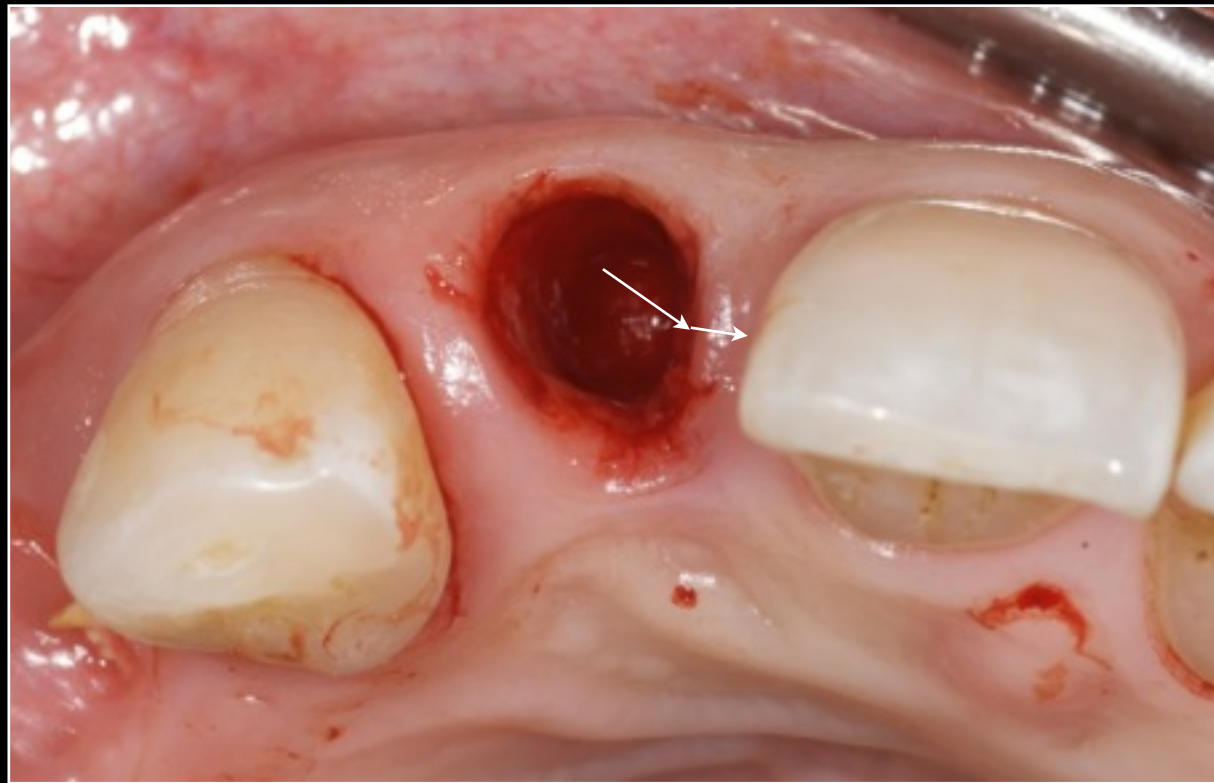

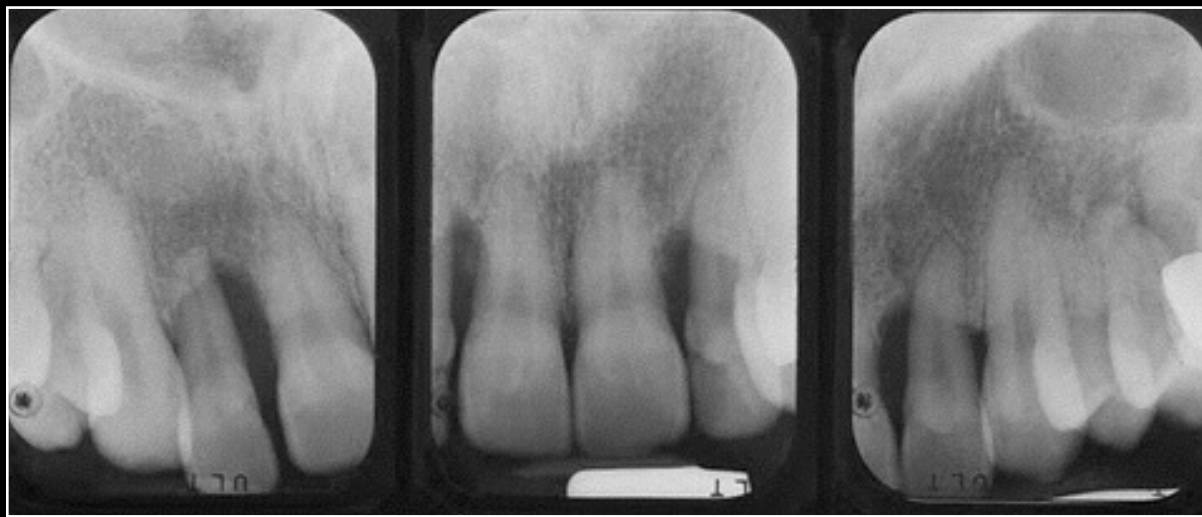

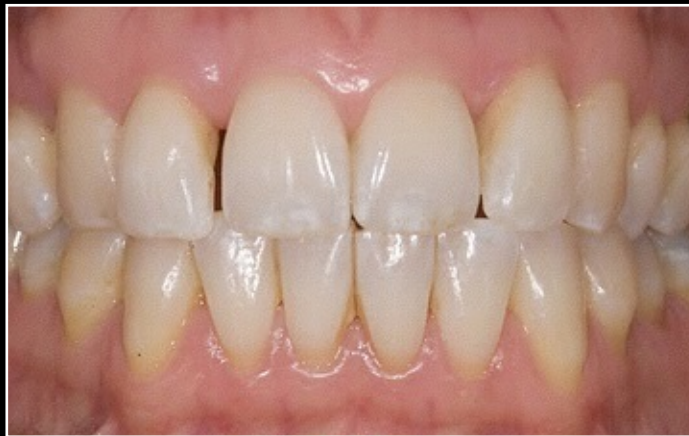

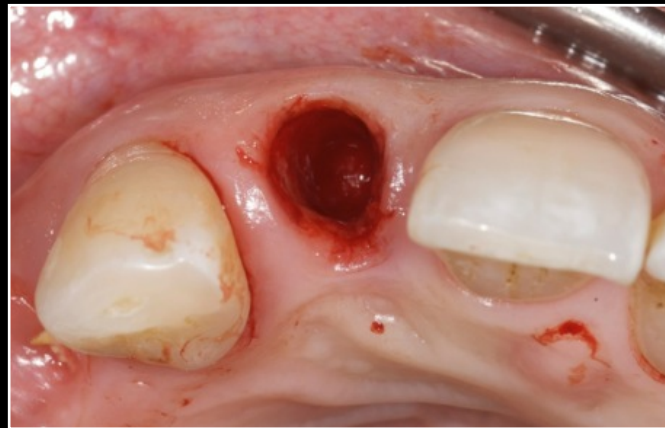

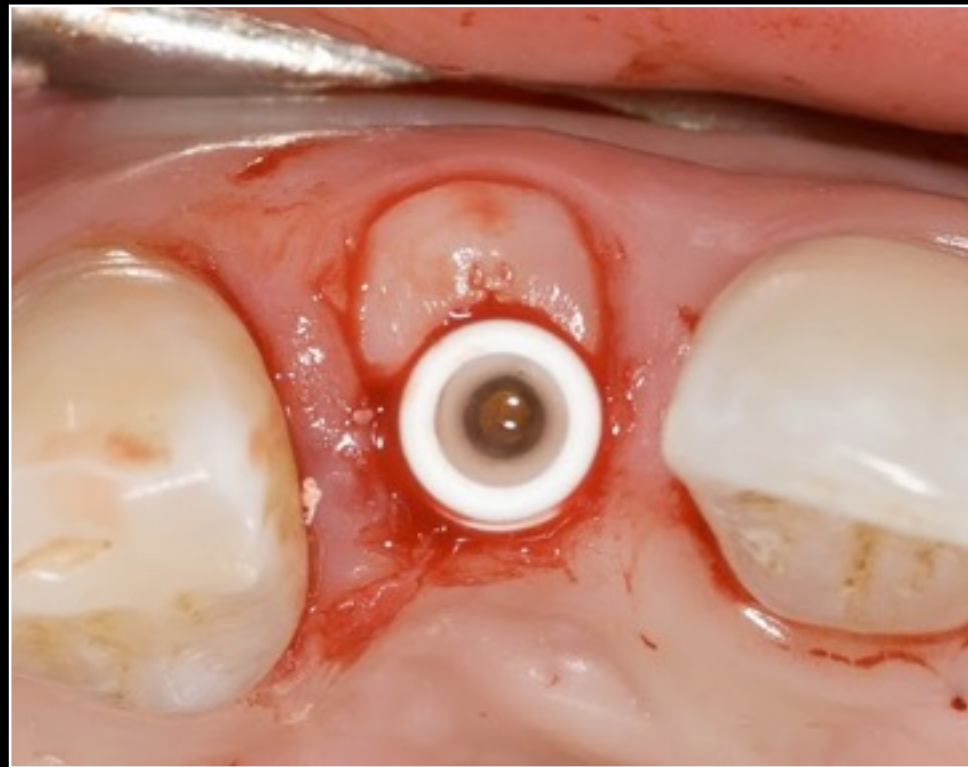

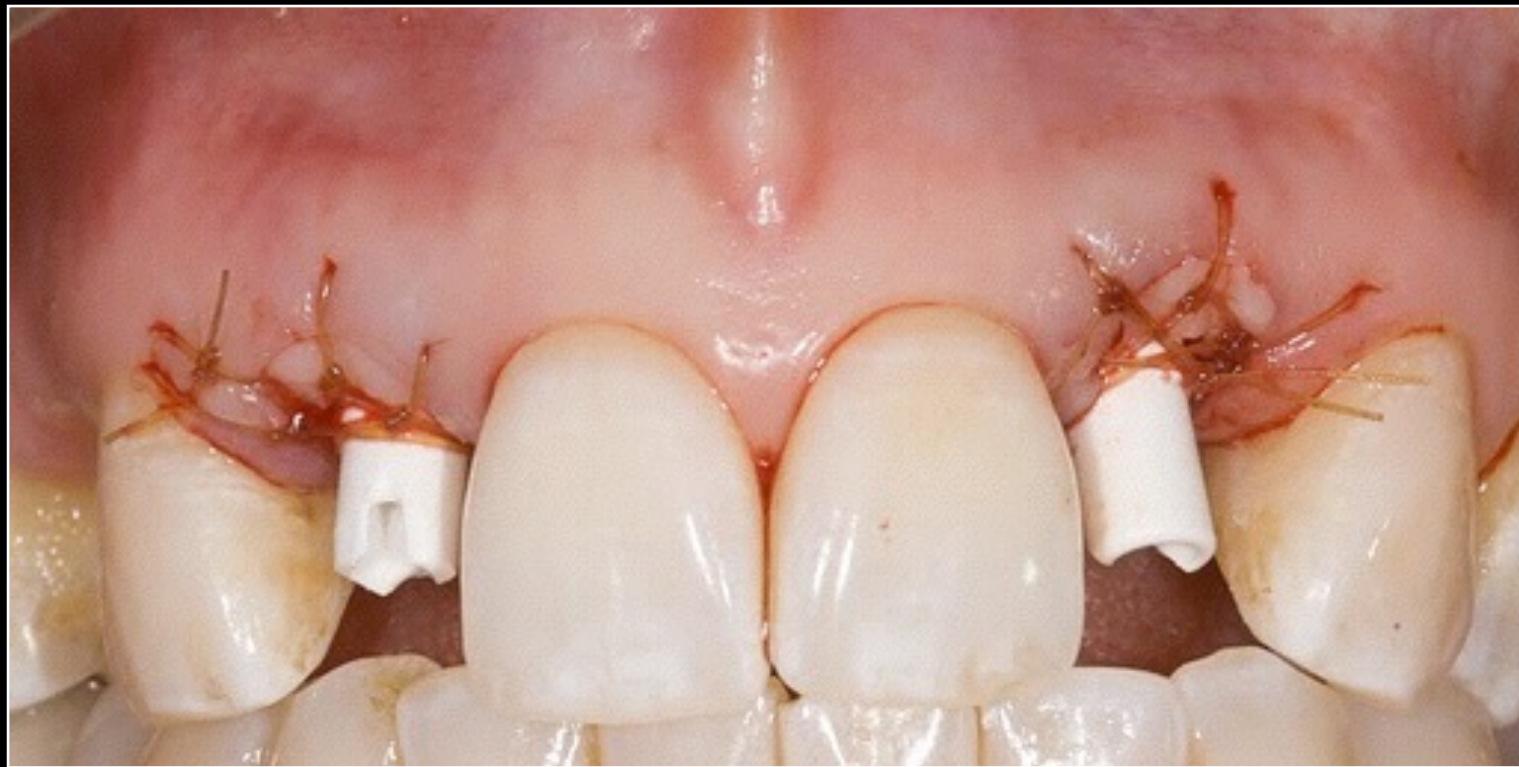

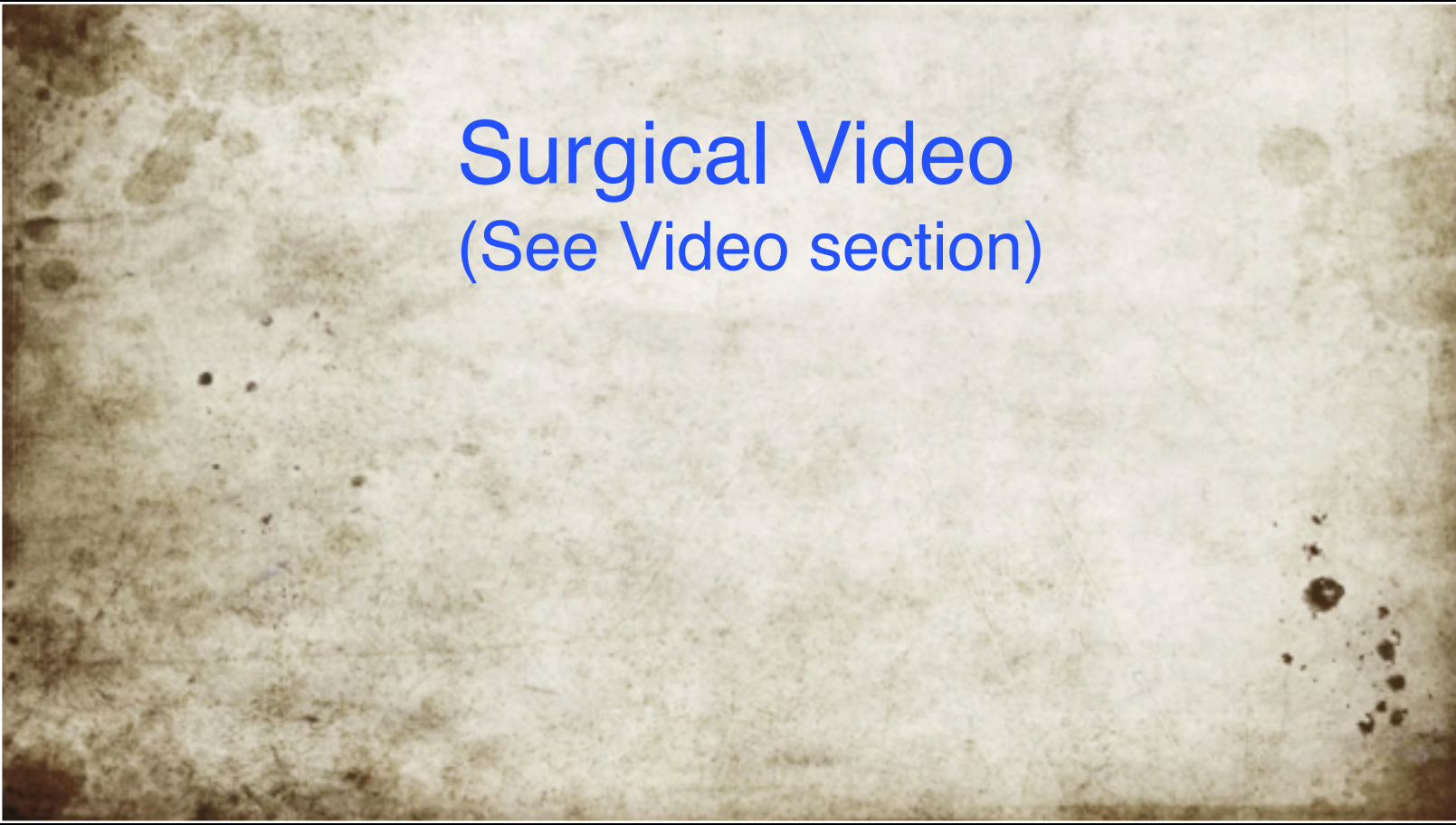

Surgical Video

(See Video section)



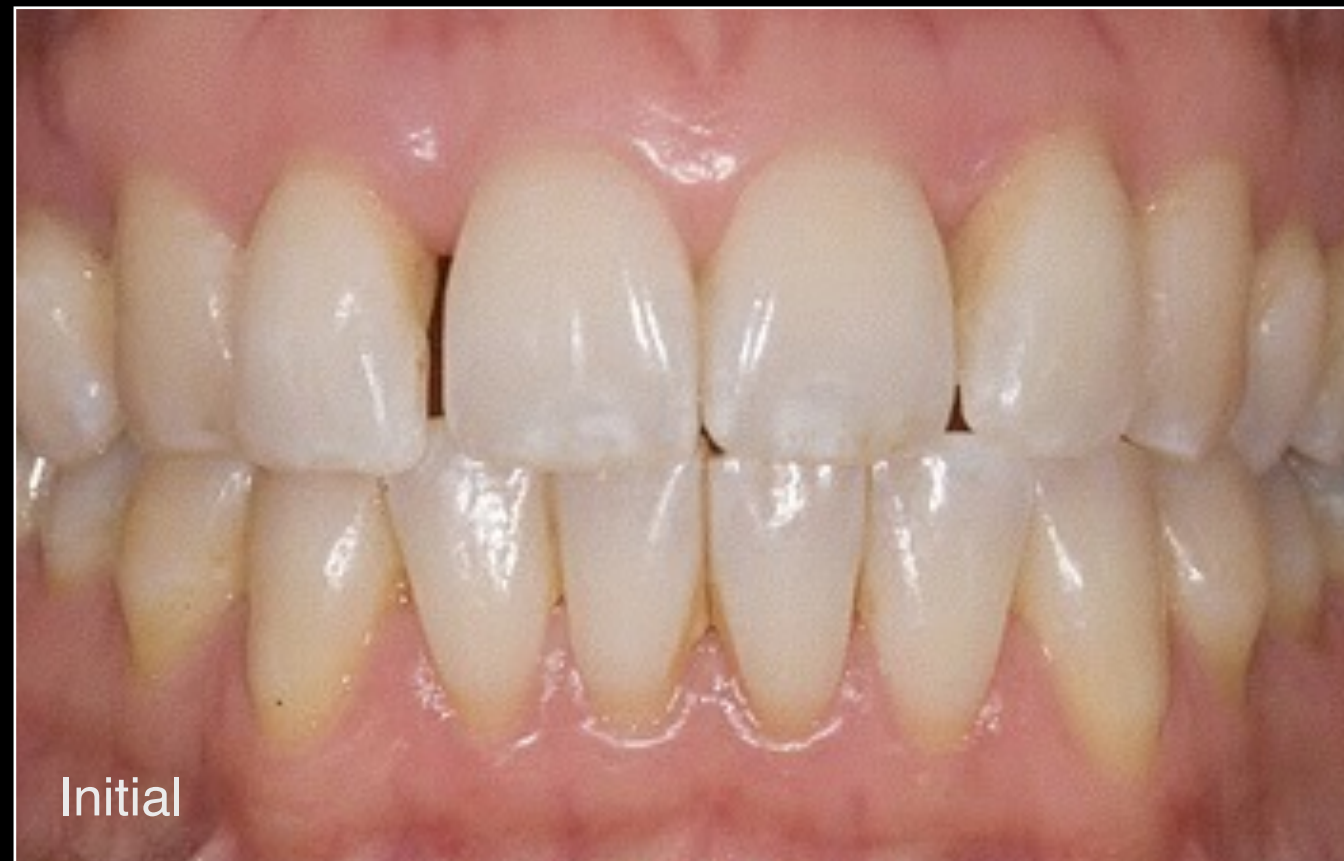

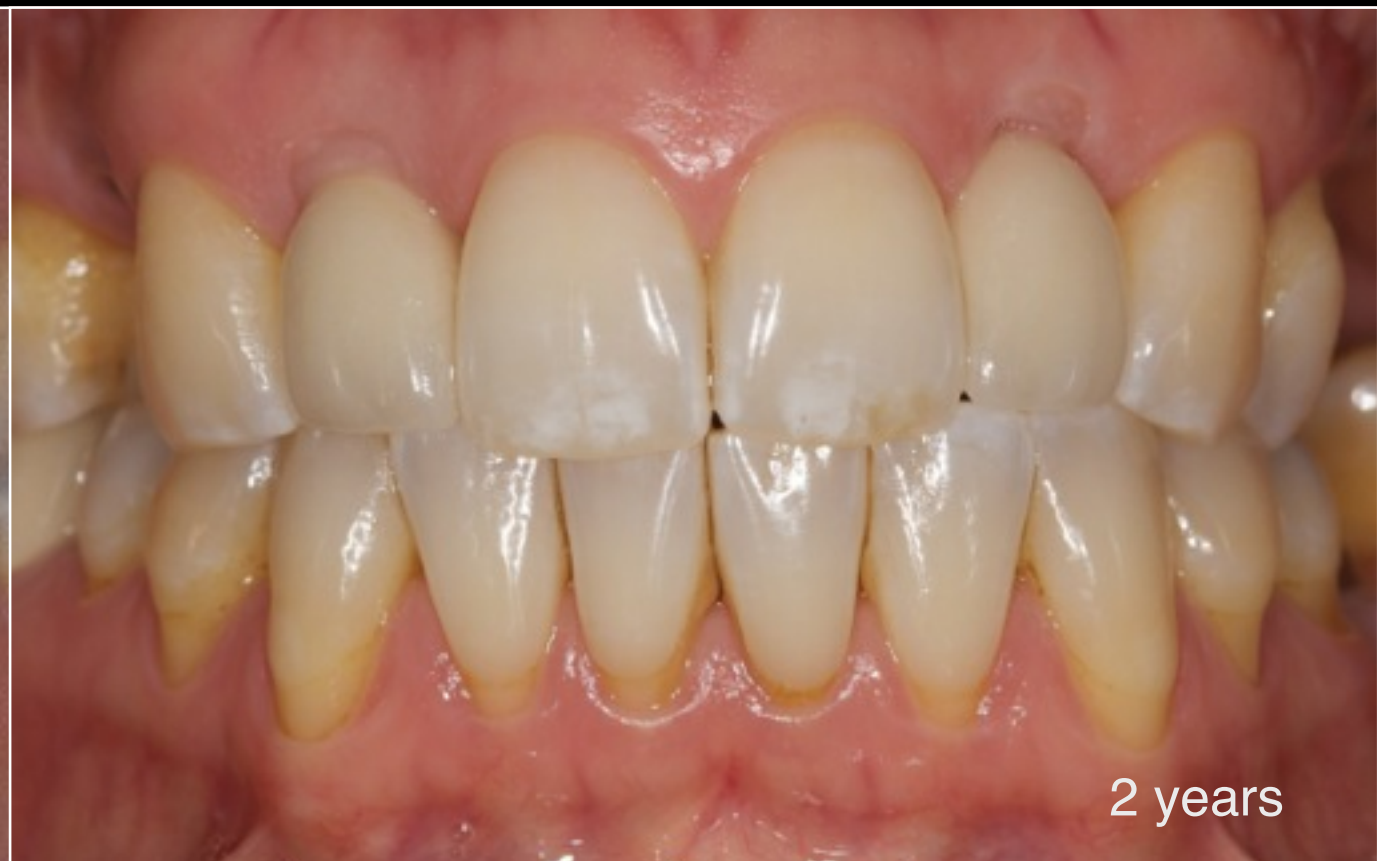

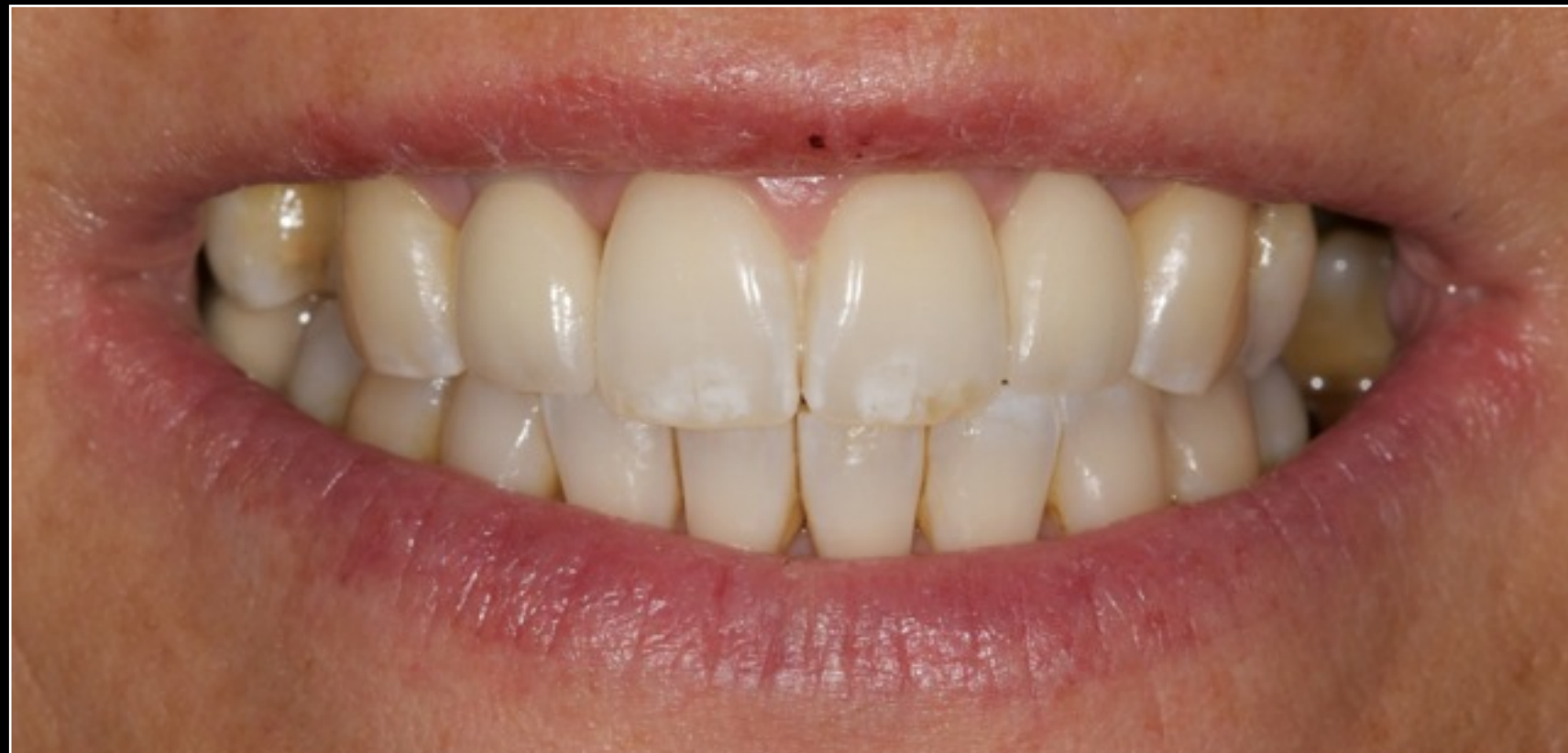

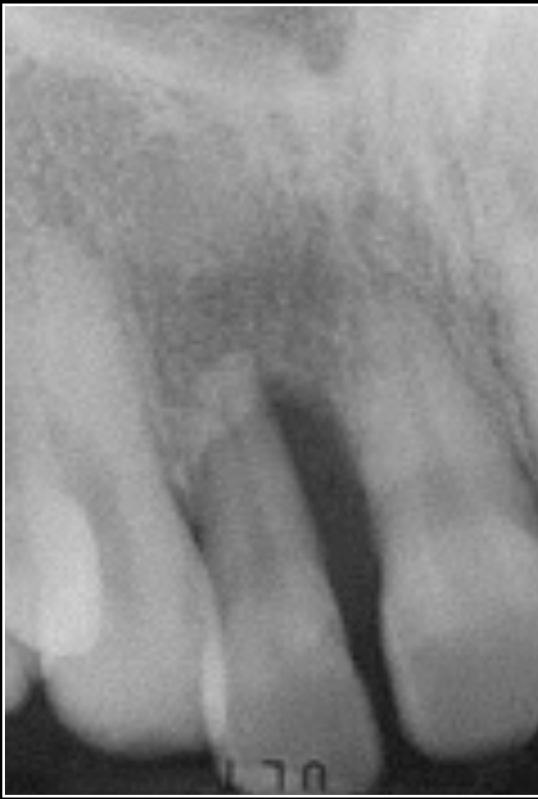

Before Surgery



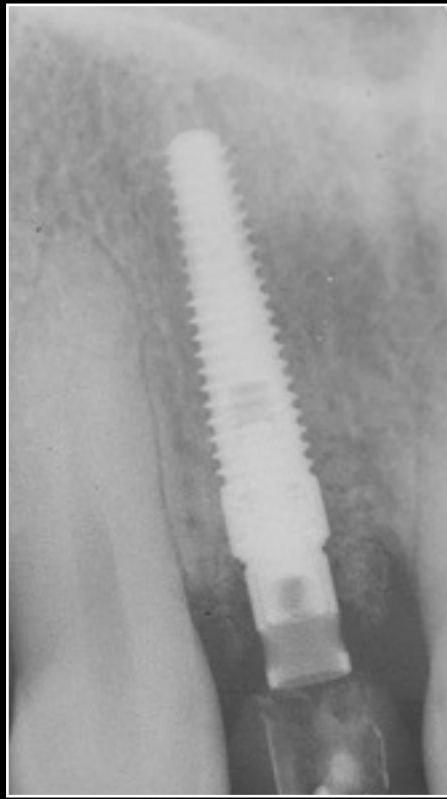

At Surgery



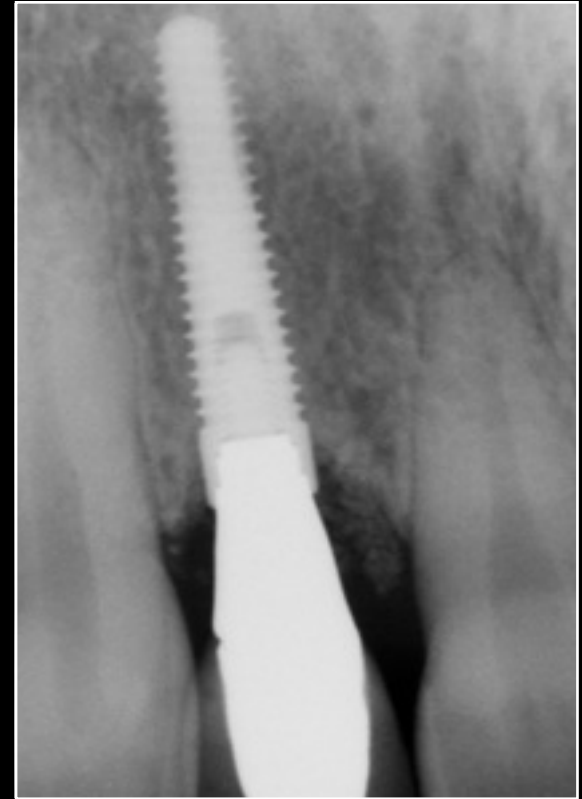

2 years



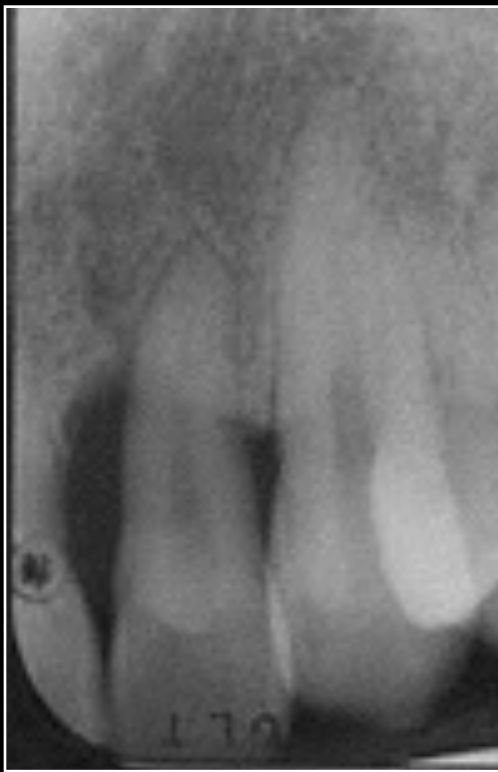

Before Surgery



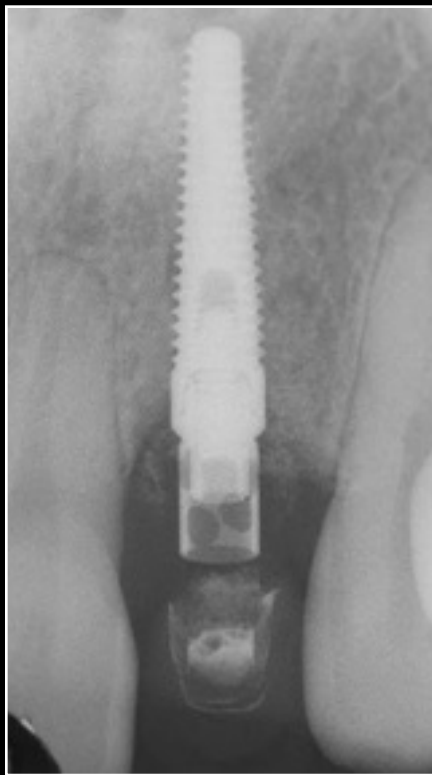

At Surgery



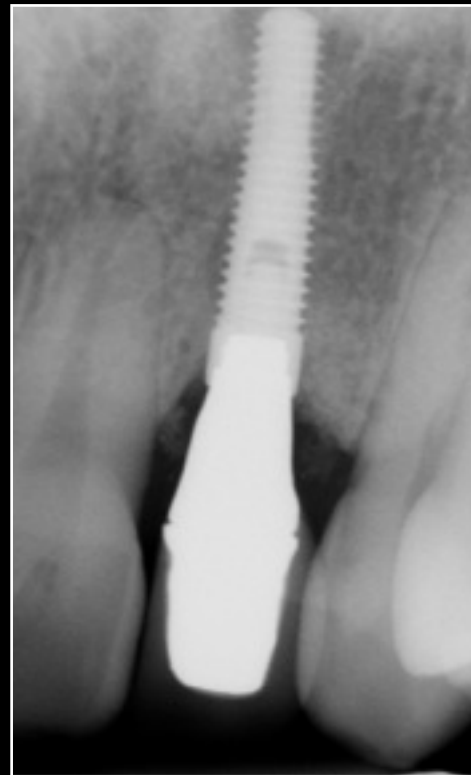

2 years